

An Unusual Cause of Myoglobinuria

Abhishek Dixit*, Sanjay Wagle, Deepa Usulumarty, Shirrang Bichu, Parag Tilve and Viswanath Billa

Bombay hospital institute of medical sciences, new marine lines, Mumbai

*Corresponding author

Abhishek Dixit, Bombay hospital institute of medical sciences, new marine lines, Mumbai, India, E-mail: dnephrologist@gmail.com.

Submitted: 08 Nov 2017; Accepted: 16 Nov 2017; Published: 31 Jan 2018

Case Report

Rhabdomyolysis is characterized by the acute breakdown of skeletal muscle, resulting in the release of muscle cell contents like myoglobin, creatine phosphokinase (CK) and lactate dehydrogenase, which can lead to acute kidney injury in severe cases. A number of etiologies have been identified in acute rhabdomyolysis including hereditary and acquired of which drugs and trauma account for the majority of cases [1]. Physical therapy is frequently prescribed and generally considered safe for weakness; deconditioning and non-specific muscle aches. Rhabdomyolysis following a massage session is unheard of. However we report a rare case of rhabdomyolysis with acute kidney injury following an aggressive massage session.

A 57 year old gentleman, who has been diagnosed to have Diabetes and Hypertension for 5 years prior, and who is reasonably well controlled on medications, presented to the hospital with fever (39°C), breathlessness and decreased urine output for a day. On examination the blood pressure was 170/100 mm of Hg, saturation of 94% and bibasilar crepitations on auscultation. He was hospitalized for his fever, breathlessness and oliguria. On investigations it was found that his serum creatinine was 5.7 mg%. The baseline creatinine was 1.1mg% just 2 months prior to this. Further investigations revealed a Hemoglobin of 12.7gm% and the total leucocyte count was 21400 /cu mm. His other blood tests revealed: aspartate aminotransferase (AST) 240 U/l, alanine aminotransferase (ALT) 550 U/l, lactic dehydrogenase (LDH) 1095 U/l, creatine phosphokinase (CPK) 58928 U/l with 100% of CPK-MM form, potassium 6.7 mEq/l, creatinine 6.3 mg/dl and urea nitrogen 76 mg/dl. Considering the possibility of acute pyelonephritis his urine analysis and urine culture was also sent. Urine routine examination showed 1-2 RBC, 1-2 WBC, protein trace and no casts. Spot Urine Protein to Creatinine ratio was 2.5 and urine cultures were sterile. Blood cultures were also sterile and the test for Leptospirosis was negative.

In view of the hyperkalemia, fluid overload and uremia he was dialyzed once and the potassium was corrected. The qualitative test of urine for myoglobin was positive. Consequently he was monitored daily for creatinine levels, LDH, CRP, TLC and CPK levels. The time-concentration curve of CPK and LDH was similar to that of WBC of peripheral blood and serum C-reactive protein (CRP) level, (close correlation between the extent of inflammation & rhabdomyolysis process). Downward trend of creatinine also associated with fall in

CPK, LDH, CRP and WBC levels. After 2 weeks, the patient was discharged with a stable creatinine. On follow a week later, his serum creatinine was 1.2 mg/dl.

To determine the etiology of raised CPK a detailed history was taken and he confessed that he regularly received body massage for 1 hour. However 1 day prior to hospitalization, he received a prolonged body massage session for 2h served by two masseurs simultaneously. The strength and intensity of this massage session was also significantly higher. He was not taking statins. He also gave history of diarrhea and vomiting 2 days prior and additionally he was also taking Olmesartan 40 mg daily for hypertension. Generalized muscle pain developed one night prior to admission but was ignored. He developed oliguria and dyspnea the next day and he was hospitalized.



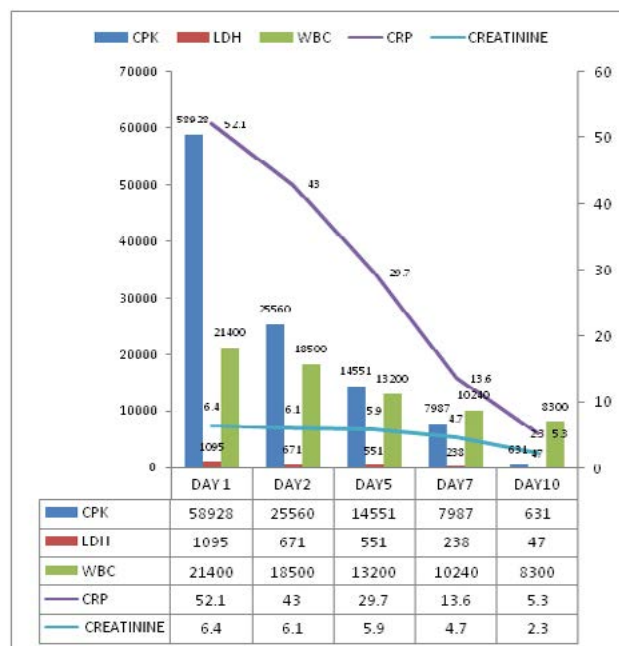

Graph: The time-concentration curve of CPK was almost parallel to that of WBC and CRP, indicating that the extent of inflammation was closely related to the rhabdomyolysis process. Note that creatinine and LDH levels also declined along with CPK levels.

Compression or pressure-induced rhabdomyolysis has been reported in coma or immobilized patients, prolonged cardiopulmonary resuscitation and obese men who received bariatric surgery, but it has rarely been associated with body massage [2]. Myoglobinuria is a key player in the complex pathogenesis of AKI only in presence of hypovolemia, hypotension, and aciduria [3]. Sinert et al. reported that AKI is not observed when nephrotoxic cofactors are absent. The 3 different pathological mechanisms involved in the development of AKI are: (i) renal hypo perfusion resulting from hypovolemia-induced renal vasoconstriction and myoglobin scavenging of nitric oxide. (ii) Heme protein exerts direct toxicity on tubular epithelial cells and free radical release by myoglobin causes oxidative injury to the tubular epithelial cells. (iii) The precipitated myoglobin, Tamm-Horsfall protein, uric acid crystals in presence of acidic urine causes tubular obstruction and decreases glomerular filtration rate [4]. Elderly and diabetic patients need to be warned that vigorous body massage may lead to this potentially dangerous. In addition, the people receiving body massage should drink

adequate amount of water before and after the massage session so as to prevent unusual episodes of rhabdomyolysis-associated AKI, which is exacerbated by volume depletion [5].

References

1. Petejova N, Martinek A (2014) acute kidney injury due to rhabdomyolysis and renal replacement therapy: a critical review. *Crit Care*. 2014 18: 224.
2. Vanholder R, Sever MS, Ereik E, Lameire N (2000) Rhabdomyolysis. *J Am Soc Nephrol* 11: 1553-1561.
3. Bosch X, Poch E, Grau JM. Rhabdomyolysis and acute kidney injury. *N Engl J Med* 361: 62-72.
4. Sinert R, Kohl L, Rainone T, Scalea T (1994) Exercise-induced rhabdomyolysis. *Ann Emerg Med* 23: 1301-1306.
5. Hojs R, Sinkovic A, Hojs-Fabjan T (1995) Rhabdomyolysis and acute renal failure following cardioversion and cardiopulmonary resuscitation. *Renal Failure* 17: 765-768.

Citation: *Abhishek Dixit, Sanjay Wagle, Deepa Usulumarty, Shrirang Bichu, Parag Tilve and Viswanath Billa (2018). An Unusual Cause of Myoglobinuria. Journal of Medical & Clinical Research 3(1):1-2.*

Copyright: ©2018 Abhishek Dixit, et al . This is an open-access article distributed under the terms of the Creative Commons Attribution License, which permits unrestricted use, distribution, and reproduction in any medium, provided the original author and source are credited.