

Research Article

Medical & Clinical Research

Giant cell glioblastoma in childhood-Pathohistological and immunohistochemical analysis, forecast and complex treatment

Lena Marinova¹, Radoslav Georgiev², Nikolay Evgeniev³

¹ Department of Radiotherapy,Complex Oncology Center,	*Corresponding author
Russe, Bulgaria.	Lena Marinova, Department of Radiotherapy, Complex Oncology Center,
² Department of Imaging, Radiation therapy and Nuclear	Russe, Bulgaria, E-mail: rad_marinova@abv.bg
medicine,UMHAT St. Marina, Varna,Bulgaria.	Submitted: 24 Jun 2021; Accepted: 29 Jun 2021; Published: 10 July 2021
³ Department of Medical Oncology, Complex Oncology Center, Russe, Bulgaria.	

Citation: Lena Marinova, Radoslav Georgiev, Nikolay Evgeniev (2021) Giant cell glioblastoma in childhood-Pathohistological and immunohistochemical analysis, forecast and complex treatment. Medical & Clinical Research 6(6): 644-648.

Abstract

A six year old child is presented with giant cell glioblastoma multiforme. The importance of pathohistological and immunohistochemical analysis is discussed for the diagnosis of this rare pathohistological subtype glioblastoma in childhood. The Magnetic Resonance Image Characteristics, unfavorable prognosis and high cancer cell resistance to radiotherapy (RT) and chemotherapy (Ch) are also highlighted. The risk of local recurrences and tumor progression is high, despite the complex treatment, including visibly total tumor surgery, postoperative RT and adjuvant Ch. By this pediatric clinical case of childhood giant cell glioblastoma multiforme, we emphasize the emerging need to optimize early diagnostics and the multidisciplinary healing approach.

Keywords: Giant cell glioblastoma multiforme, Childhood brain tumor, Surgery, Postoperative radiotherapy, adjuvant chemotherapy, Multidisciplinary treatment

Introduction

The giant cell glioblastoma (GCG) is rare aggressive brain neoplasm predominantly comprised of multinucleus giant cells with abundant eosinophilic cytoplasm [1]. For the first time this histology was published by Schmincke, and the name "giant cell glioma" was defined by Meyer in 1913 [2,3]. GCG is diagnosed in 1%-5% of all glioblastomas multiforme (GM) [4-9]. Recent studies report for an incidence of 1% in adults and 3% in children among all glioblastoma cases [10]. This aggressive brain neoplasm is a patomorphological subgroup of GM, extremely rarely diagnosed in childhood [8,11]. Despite multimodal treatment, average overall survival is only 12 months [1]. Through this clinical case we are trying to expand the scarce database associated with pathohistological tumor characteristics, imaging diagnostics and multimodal treatment of this rare children's brain tumor.

Clinical Case

We present a 6 year old child with headaches, vomiting and drowsiness. MRI of the brain performed in July 2014, revealed brain tumor in a left frontal area. The first operation was with a volume of biopsy (dotting of the tumor cystic part). in August 2014, due to symptoms related to increased intracranial pressure,

a subtotal tumor surgery, one cycle Ch (Vincristin, Etoposide and Cisplatin), Intensity Modulated Radiotherapy (IMRT) by VMAT technique up to total dose (TD) 56 Gy with daily dose (DD) 1.8 Gy and followed by four cycles Ch with Etoposide, Cisplatin and Cyclophosphamide were performed. Control MRT in January 2015 visualizes local tumor relapse. In February 2015, reoperation -Adimo total tumor exhibition was carried out. Treatment continued with 6 cycles Temozolomide. Control MRT in April 2015 established tumor progression. The child is considered as inoperable. Due to brain edema with increased intracranial pressure, anti-edematous and symptomatic treatment was performed. The child died In July 2015.

From the Studies Histological Result

Glioblastoma multiforme, giant cell subtype, G4 on the World Health Organization (Figure 1). MRT of a core brain before visibly total tumor excision/August 2014-cystic annular-contrast capturing lesion in a left front-parietal area with a maximum diameter of 46 mm (Figure 2 and Figure 3).

Control CT of a brain after visibly total tumor excision/August 2014: Data on a small suprai and subdural effusion under the bone

lambo left supratventorially frontocally and front with lightweight compression and dislocation to the right of the left-handed horn of the left-handed ventricle. Diffuse edema of left largebrain hemisphere (Figure 4). Intensity modulated radiotherapy (IMRT) on VMAT technology in the tumor bad up to TD 56 Gy with DD 1.8 Gy under the protection of anti edematous drugs and antiinflammatory therapy was conducted (Figure 5).

Control MRT/January 2015: After RT and after four cycles Ch by Etoposide, Cisplatin and Cyclophosphamide- Date for a new circle lesion parasigital to the left with a diameter of 12.5 mm, involving corpus callosum, grown to 15x10 mm. After contrasting increases the signal. Intraoperative/February 2015-Two recurrent tumor nodes with a macroscopic type of high-level glioma are visualized, which are visibly totally eliminated. One of the nodes is depth of the middle frontal girus, back from the porencephal cyst on the left and another cyst on the left, engaging the knee of the corpus callosum and reaching contralateral roof of right lateral ventricle to the head of the nucleus caudatus.

Control MRT/April 2015: Residual tumor connected to the wall of the porencephal cyst and prominent to a corpus callosum.

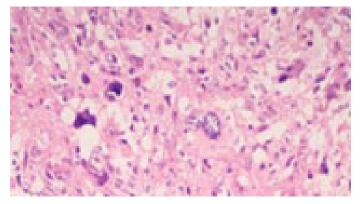

Figure1: Photomicrograph of giant cell multiforme glioblastoma showing plomorphic giant astrocytes/H&E x100.

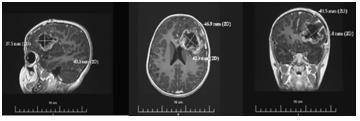

Figure 2: MRT with contrast/sagittal, axial and frontal images -Annular contrast accumulating formation in left frontoparietal area with maximum diameter of 46 mm.

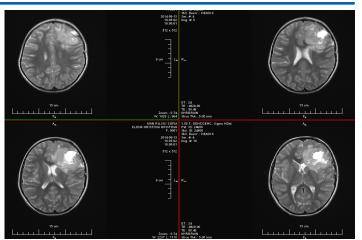

Figure3: Axial MRT-FLAIR images of a frontoparietal tumor, located on the left with non-homogeneous postcontrast accumulations with approximate edema and mass- effect.

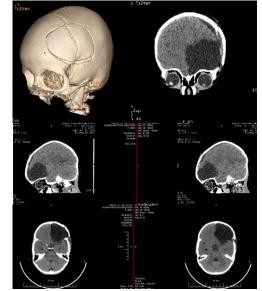

Figure 4: Postoperative CT after fronto-parietal craniotomy with visibly total tumor excision.

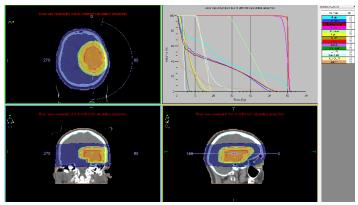

Figure 5: Intensity Modulated Radiotherapy by VMAT technique up to TD 56 Gy with DD 1.8 Gy.

Discussion

In childhood, the giant cell glioblastoma multiforme (GCG) occurs in 0.2% of all brain neoplasms [12,13]. Clinical cases in children below 10 years of age are 6% and those between 10-20 years. 9% of all brain tumors [14]. The glioblastoma multiforme IDH wild type encompasses giant cell glioblastoma, gliosarcoma and epithelioid glioblastoma [15]. The GCG is a rare subgroup of glioblastomas diagnosed in 5% of all multiforme glioblastomas [16] It is most commonly diagnosed as a supratentorial lesion, mostly in the temporal brain [17]. It is seldom diagnosed frontal, parietal or cerebellar GCG localization, as well as a multifocal tumor [18-20].

Pathohistological Characteristics and Immunohistochemistry

The presented rare clinical case emphasizes on a number of important aspects. First of all, the aggressive pathologistological variant "giant cell glioblastoma" with analaplastic ultimate undifferentiated glial cells with high mitotic activity (Figure 1). GCG is an aggressive, WHO grade IV, diffuse glioma of astrocytic lineage featuring cellular pleomorphism, nuclear atypia, mitotic activity, diffuse growth pattern, microvascular proliferation or necrosis [15]. It mainly contains pleomorphic, giant and multinucleated cells [15,21] along with a abundant reticular stroma and high frequency of P53 mutations [8,18,22]. The characteristic pathohistological morphology of GCG consists of abundant, bizarre appearing tumor giant cells, many multinucleated, smaller fusiform cells, extensive necrosis, brisk mitotic activity, abundant stromal reticulin and occasional perivascular lymphocyte cuffing [9]. Immunohistochemical analysis of tumor cells reports positive expression of the tumor cells revealed glial fibrillary acidic protein (GFAP), which suggested an astroglial origin, positive expression for S100, vimentin, p53, beta III tubulin [9,21] and negative for EMA (epithelial membrane antigen) [10]. Alpha I-antitrypsin was detected with relatively high frequency in the giant cells, and its presence may explain their bizarre sizes and pericellular reticulin fiber formation [23].

Image Diagnostics

Giant cell glioblastoma is observed typical CT and MRI image: Hipotense cystic lesion of T1 and T2, annular accumulating contrast and necrosis. These changes are associated with the approximate edema and the MASS-effect [8]. This typical MRT image is visible very clearly on Figure 2. The FLAIR image presents a left cerebral frontoparietal tumor with nonhomogeneous post-contrast accumulations, approximated edema and MASS-effect (Figure 3).

Prognosis

In principle, glioblastomas are aggressive brain neoplasms with poor prognosis and average survival 10-12 months [24-26]. Of the surveys comparing the survival of the GCG with the classic GM variant, there are better healing results in the average survival of 11 months, while in the classic subtype survival is only 8 months [4-7,21,27-34]. Reported 5 years survival for GCG is barely 0.5%-5% [35-38]. For GCG patients, factors influencing survival included age at presentation, tumor size, extent of resection, adjuvant RT use and tumor atypical locations (i.e., brainstem, ventricle, or cerebellum) [1,8]. In this neoplasm lymphocytes seem to play a major prognostic role and giant-monstrous cells are indirectly implicated, reasonably enhancing the host's immune response by magnifying the antigenic stimulus [4]. The larger volume of neurosurgical operation is associated with a better forecast [39]. In the clinical case presented, despite the two-time visible total tumor excision of the primary tumor and marginal relapse, we monitored rapid expansion of residual tumor cells. We reported significant tumor progression against the background of adjuvant RT and Ch due to the exceptional radio- and chemoresistance of giant glioblastoma cells.

Complex Treatment

Among high-malignancy gliomas, children's multiforme glioblastoma is a particular challenge in terms of therapeutic behavior [11,15,40-42]. The curative benefit of the maximum safe tumor resection followed followed by adjuvant RT [4,43-46], or by an adjuvant RT combined with Ch [47]. Patients who did not have a gross total resection have a higher mortality rate [48]. The most effective complex treatment that improves the survival of patients includes surgery combined chemo-radiotherapy as well as prolonged adjuvant chemotherapy with Temodal, which is the standard GCG treatment in childhood [49-52]. Despite the progress of neurosurgery and adjuvant antitumor treatment, average survival is only 12 months, without significant improvement over the last 30 years[53-54]. Temodal was introduced as efficient chemotherapy (Ch), but its application (simultaneously or adjuvant with RT) prolonged overall survival by 2 months [55]. Postoperative RT with radical doses over TD 54Gy significantly improves GCG survival [56,57]. Early diagnosis with gross total resection and adjuvant chemotherapy might increase the survival period [10]. The healing results are not optimized, despite the introduction of hyperfractionated RT and high-tech radical techniques such as IMRT and Cyberknife RT [50,58]. In the clinical case, we reported 12 months survival, despite the complex treatment including three operations, IMRT with a high radical dose and adjuvant Ch. This unsatisfactory survival is similar to the number of authors published in the medical literature [1,4,28].

Conclusion

The giant cell glioblastoma in childhood is extremely rare and aggressive brain neoplasm. The prognosis remains poor, despite multimodal treatment, including multiple operations, postoperative RT and adjuvant Ch on various regimens. GCGB in childhood is an extremely radio- and chemoresistance tumor. The radio- and chemoresistance, as well as the aggressive malignant characteristics of giant glioblastoma cells are associated with high risk of local recurrences. To increase cellular radiosensibility and improvement of healing results, early diagnosis is required, applying high technological radiation in larger volumes combined with chemotherapy or targeted therapy.

References

- 1. Ohgaki H, Peraud A, Nakazato Y (2000) Giant cell glioblastoma. In: Kleihues P, cavenee WK, eds. World Health Organization Classification of Tumours: Pathology and Genetics of Tumours of the Nervous System. Lyon, France: IARC Press 40-41.
- 2. Schmincke A (1909) Beitrag zur lehre der ganglioneurome: ein ganglioneurom des gehirns. Beitr Pathol Anat 47:354-371.
- 3. Meyer O (1913) Ein besonder typus von riesenzellengliom. Frankf Z Pathol 14:185-203.

- 4. Palma L, Celli P, Maleci A (1989) Malignant monstrocellular brain tumors: a study of 42 surgically treated cases. Acta Neurochir (Wien) 97:17-25.
- 5. Shinojima N, Kochi M, Hamada J (2004) The influence of sex and the presence of giant cells on postoperative long-term survival in adult patients with supratentorial glioblastoma multiforme. J Neurosurg 101:219-226.
- 6. Artico M, Cervoni L, Celli P (1993) Supratentorial glioblastoma in children: a series of 27 surgically treated cases. Childs Nerv Syst 9:7-9.
- Kevin R Kozak, John S Moody (2009) Giant cell glioblastoma: A glioblastoma subtype with distinct epidemiology and superior prognosis. Neuro Oncol 11(2):183-191.
- Sachin A Borkar, Lakshmiprasad G, Kiran C Subbarao (2013) Giant cell glioblastoma in the pediatric age group: Report of two cases.J of Pediatric Neurosciences 8(1):38-40.
- https://www.pathologyoutlines.com/topic/ cnstumorglioblastomagiantcell.html. Accessed June 5th, 2021.
- Suraj S, Sushan H, Akash R (2020) Giant cell glioblastoma in 6-year-old kid: Report of an unusual case. Clinical case reports 8: 2936-2940.
- 11. Prabal D, Mehar Chand S, Bal C (2006) Giant cell glioblastoma multiforme: report of a case with prolonged survival and transformation to gliosarcoma. Child's Nerv Syst (22): 314–319.
- 12. De Prada I, Cordobes F, Azorín D (2006) Pediatric giant cell glioblastoma: a case report and review of the literature. Childs. Nerv Syst 22: 285-289.
- Borgo MC, Pereira JL, Lima FB, Brandão RA (2010) Glioblastoma multiforme in childhood: a case report. Clinics (Sao Paulo) 65:923-925.
- 14. Thomas E Merchant, Ian F Pollack, Jay S Loeffler (2010) Brain tumors across the age spectrum: biology, therapy, and late effects. Semin Radiat Oncol 20(1): 58–66.
- 15. Rondinelli PIP, Martinez CAO (2002) Metástases intrarraquidianas de glioblastoma multiforme supratentorial da infância: relato de caso. Arq Neuro Psiquiatr 60:643–646.
- Palma L, Celli P, Maleci A, Di Lorenzo N, Cantore G (1989) Malignant monstrocellular brain tumours: A study of 42 surgically treated cases. Acta Neurochir (Wien) 97:17-25.
- 17. De Prada I, Cordobes F, Azorin D (2006) Paediatric giant cell glioblastoma: A case report and review of the literature. Childs Nerv Syst 22:285-289.
- Ohgaki H, Peraud A, Nakazatoy Y (2000) Watanabe K, von Deimling A. Giant cell glioblastoma. In: Kleihues P, Cavenee WK, editors. Pathology and genetics of tumours of the nervous system. Lyon: IARC 40-41.
- 19. Margetts JC, Kalyan-Raman UP (1989) Giant celled glioblastoma of brain: A clinico-pathological and radiological study of ten cases (including immunohistochemistry and ultrastructure) Cancer 63:524-531.
- 20. Parekh HC, Sharma RR, Prabhu SS (1993) Multifocal giant cell glioblastoma: A case report. Surg Neurol 40:151-154.
- 21. Akslen LA, Mork SJ, Larsen JL, Myrseth E (1988) Giant cell glioblastoma: a work-up of 2 cases with long survival. Acta Neurol Scand 79:194-199.
- 22. Meyer-Puttlitz B, Hayashi Y, Waha A (1997) Molecular genetic analysis of giant cell glioblastomas. Am J Pathol

151:853-857.

- 23. Katoh M, Aida T, Sugimoto S (1995) Immunohistochemical analysis of giant cell glioblastoma. Pathol Int 45(4): 275-282
- Deb P, Sharma MC, Mahapatra AK (2005) Glioblastoma multiforme with long term survival. Neurol India 53(3):329-332.
- 25. Kleihues P, Burger PC, Collins VP (2007) Glioblastoma. In: Kleihues P, Cavenee WK, editors. World Health Organization Classification of Tumours, Pathology and Genetics of Tumours of the Nervous System. Lyon, France: IARC Press 29-39.
- 26. Louis DN, Ohgaki H, Wiestler O, Cavenee WK (2007) World Health Organization Classification of Tumours, Pathology and Genetics of Tumours of the Nervous System. Lyon, France: IARC Press 33-49.
- 27. Becker DP, Benyo R, Roessmann U (1967) Glial origin of monstrocellular tumor: case report of prolonged survival. J Neurosurg 26:72-77.
- 28. Margetts JC, Kalyan-Raman UP (1989) Giant-celled glioblastoma of brain: a clinico-pathological and radiological study of ten cases (including immunohistochemistry and ultrastructure). Cancer 63:524-531.
- Burger PC, Vollmer RT (1980) Histologic factors of prognostic significance in the glioblastoma multiforme. Cancer 46:1179-1186.
- Klein R, Molenkamp G, Sorensen N, Roggendorf W (1998) Favorable outcome of giant cell glioblastoma in a child: report of an 11-year survival period. Childs Nerv Syst 14:288-291.
- 31. Sabel M, Reifenberger J, Weber RG (2001) Long-term survival of a patient with giant cell glioblastoma: case report. J Neurosurg 94:605-611.
- 32. Kroh H, Matyja E, Marchel A (2004) Heavily lipidized, calcified giant cell glioblastoma in an 8-year-old patient, associated with neurofibromatosis type 1 (NF1): report of a case with long-term survival. Clin Neuropathol 23:286-291.
- 33. Deb P, Sharma MC, Chander B (2006) Giant cell glioblastoma multiforme: report of a case with prolonged survival and transformation to gliosarcoma. Childs Nerv Syst 22:314-319.
- 34. Gullotta F, Casentini L, Neumann J (1980) Giant cell gliomas of the temporal lobe. Acta Neurochir (Wien) 54:25-31.
- 35. Behin A, Hoang-Xuan K, Carpentier AF, Delattre JY (2003) Primary brain tumours in adults. Lancet 361:323-331.
- 36. McLendon RE, Halperin EC (2003) Is the long-term survival of patients with intracranial glioblastoma multiforme overstated? Cancer 98:1745-1748.
- 37. Scott JN, Rewcastle NB, Brasher PM (1999) Which glioblastoma multiforme patient will become a long-term survivor? A population-based study. Ann Neurol 46:183-188.
- Shinojima N, Kochi M, Hamada J (2004) The influence of sex and the presence of giant cells on postoperative long-term survival in adult patients with supratentorial glioblastoma multiforme. J Neurosurg 101:219-226.
- 39. Hess KR (1999) Extent of resection as a prognostic variable in the treatment of gliomas. J Neurooncol 42:227-31.
- 40. Tamber MS, Rutka JT (2003) Pediatric supratentorial highgrade gliomas. Neurosurg Focus 14(2):e1.
- 41. Pollack IF (1999) The role of surgery in pediatric gliomas. J Neuro-Oncol 42:271–288.
- 42. Artico M, Cervoni L, Celli P (1993) Supratentorial glioblastoma in children: a series of 27 surgically treated

cases. Childs Nerv Syst 9:7–9.

- 43. Curran WJ, Scott CB, Horton J (1993) Recursive partitioning analysis of prognostic factors in three Radiation Therapy Oncology Group malignant glioma trials. J Natl Cancer Inst 85;704-710.
- 44. Quigley MR, Maroon JC (1991) The relationship between survival and the extent of the resection in patients with supratentorial malignant gliomas. Neurosurgery 29:385-389.
- 45. Devaux BC, O'Fallon JR, Kelly PJ (1993) Resection, biopsy, and survival in malignant glial neoplasms. A retrospective study of clinical parameters, therapy, and outcome. J Neurosurg 78:767-775.
- Laws ER, Parney IF, Huang W (2003) Survival following surgery and prognostic factors for recently diagnosed malignant glioma: data from the Glioma Outcomes Project. J Neurosurg 99:467-473.
- 47. Perkins SM, Rubin JB, Leonard JR (2011) Glioblastoma in children: a single-institution experience. Int J Radiat Oncol Biol Phys 80(4):1117-1121.
- 48. Abdulrahman AKB, Bin Abdulrahman AK, Bukhari YR (2014) Does giant cell glioblastoma have a better prognosis in comparison to glioblastoma multiform? A secondary analysis of the SEER database from 1985-2014.
- 49. Adamson C, Kanu OO, Mehta AI (2009) Glioblastoma multiforme: a review of where we have been and where we are going. Expert Opin Investig Drugs 18:1061-1083.
- 50. Piroth MD, Gagel B, Pinkawa M (2007) Postoperative

radiotherapy of glioblastoma multiforme: analysis and critical assessment of different treatment strategies and predictive factors. Strahlenther Onkol 183:695-702.

- 51. Robins HI, Chang S, Butowski N, Mehta M (2007) Therapeutic advances for glioblastoma multiforme: current status and future prospects. Curr Oncol Rep 9:66-70.
- 52. Buckner JC, Brown PD, O'Neill BP (2007) Central nervous system tumors. Mayo Clin Proc 82:1271-1286.
- 53. Sathornsumetee S, Rich JN (2006) New treatment strategies for malignant gliomas. Expert Rev Anticancer Ther 6:1087-1104.
- 54. Noda SE, El-Jawahri A, Patel D (2009) Molecular advances of brain tumors in radiation oncology. Semin Radiat Oncol 19:171-178.
- 55. Fernandes C, Costa A, Osório L (2017) Current Standards of Care in Glioblastoma Therapy. In: De Vleeschouwer S, editor. Glioblastoma. Brisbane (AU): Codon Publications.
- Filippini G, Falcone C, Boiardi A (2008) Prognostic factors for survival in 676 consecutive patients with newly diagnosed primary glioblastoma. Neuro Oncol 10:79-87.
- 57. Odrazka K, Petera J, Kohlova T (2003) Prognostic impact of hemoglobin level prior to radiotherapy on survival in patients with glioblastoma. Strahlenther Onkol 179:615-619.
- 58. Villavicencio AT, Burneikiene S, Romanelli P (1999) Survival following stereotactic radiosurgery for newly diagnosed and recurrent glioblastoma multiforme: A multicenter experience. Neurosurg Rev 32:417-424.

Copyright: ©2021: Lena Marinova, et al. This is an open-access article distributed under the terms of the Creative Commons Attribution License, which permits unrestricted use, distribution, and reproduction in any medium, provided the original author and source are credited.